

Available Online at: www.ijmacr.com

Volume - 2, Issue - 4, July - August - 2019, Page No.: 113 - 115

Adenofibroma of Fallopian Tube in Pregnancy: A Rare Case Report

DR Sushila Chaudhary, Associate Professor, Department of Obstetrics & Gynecology, PGIMS, Rohtak, Haryana DR Savita Rani Singhal, Senior Professor, Department of Obstetrics & Gynecology, PGIMS, Rohtak, Haryana DR Anjali Gupta, Professor, Department of Obstetrics & Gynecology, PGIMS, Rohtak, Haryana DR Smriti Anand, Assistant Professor, Department of Obstetrics & Gynecology, PGIMS, Rohtak, Haryana DR Nisha Marvah, Professor, Department of Pathology PGIMS, Rohtak, Haryana

Corresponding Author: DR Sushila Chaudhary, Associate Professor, Department of Obstetrics & Gynecology, PGIMS

Rohtak, Haryana

Type of Publication: Case Report

Conflicts of Interest: Nil

Abstract

Adenofibroma of fallopian tube are benign and rare tumor which are usually asymptomatic and discovered incidentally. We report a case of large fallopian tube adenofibroma which was discovered during lower segment caesarean section and managed by conservative surgery only without the need of salpingectomy.

Introduction

Benign and malignant neoplasm of fallopian tube are uncommon. Adeno-fibromas are benign ,solid ,rare ,fallopian tube tumor which are analogous to adeno-fibroma of ovary¹ .Most common benign fallopian tube tumor is adenomatoid tumor of less than 1 cm. ².Till now only three cases of fallopian tube Adeno-fibroma with pregnancy are reported in literature³.These tumors are usually asymptomatic ,require only tumor excision. We report a case of large fallopian tube adenofibroma, discovered incidentally during caesarean section in which we have removed the tumor only, fallopian tubes and fertility well preserved.

Case report

21 year old G2 female with 39 weeks pregnancy was planned for elective caesarean section in view of previous caesarean section with short inter pregnancy interval. Her

previous baby was still birth and caesarean section was done due to major degree of placenta Previa. After doing caesarean section in usual way, as per protocol bilateral fallopian-tubes and ovaries were examined and observed that Fimbria of left fallopian tube had a solid papillary growth of size9×4 cm (Figure 1,2) .Right fallopian tube and both ovaries were normal. Abdominal palpation of under surface of diaphragm, liver, ascending colon, descending colon, pouch of Douglas were done and found apparently normal. Fimbria growth sent for frozen section which revealed benign nature. Seeing the young age, one live issue, gross appearance of the growth and frozen section report decision in favour of excision of growth only was taken so that fertility of patient can be preserved. Post - operative period was uneventful. Histopathology of excised growth revealed adenofibroma with congested decidualized stroma with mixoid degeneration.(Figure-3)

Discussion

Fallopian tube neoplasms are rare. Mostly they are present in lumen of the tube and infundibulum and Ampullary region but in some cases these tumors may be seen at Fimbria .In our case adenofibroma of left fallopian tube was seen at Fimbria. Usually these tumors are small .5-

3cm may be cystic with coarse capillary excrescences, tumors have benign course and no malignant potential and usually asymptomatic .In a first case reported by Kanbour 4, intramural portion of fallopian tube was involved .Most of these tumors are benign mixed mullarian origin analogous to tumors of cervix and ovary⁵ Fallopian tube adenofibroma less than 3mm are incipient adenofibroma. In both adenofibroma and incipient adenofibroma stromal cell proliferation and, glandular cell proliferation are inhibin and CD10 positive. In a case reported by Pandey et al ⁶ incidental finding of left Fimbrial cyst during lower cesarean section was cyst adeno-fibroma. In present case size of tumor was large (9cm×4cm with solid, papillary excrescences .Gross appearance of fallopian tube was normal and patient had only one live child so only excision of growth was done without altering the integrity of fallopian tube. It was a incidental disc ovary but needs reporting because of rare association of tumor with pregnancy and management done by excision of tumor and preserving the fertility.

Conclusion

Adeno-fibromas are benign tumors and if we are not aware of the entity we may we go ahead with salpingectomy even in young females.

References

- Bossuyt V, Medeiros F, Drapkin R, Folkins AK, Crum CP, Nucci MR.Adenofibroma of fimbria:A commonentity that isindistinguishable from ovarian adeno fibroma .Int J GynecologyPathol 2008;27: 390-397
- Mondal S K .Adeno-fi broma and ectopic pregnancy of left fallopian tube: A rare coexistence. J ObstetGynaecol Res.2010,36:690-92..
- KhatibYasmeen, Patel. D Richa, S Anuja, Kashikar, Chavan Komal: Serous papillary adeno-fibroma of the fallopian tube: A case report and short review of

literature ;IND J OF PATH MICRO-58(4), OCT-DEC 2015

- 4. Kanbour AI ,Burgess F ,Salazar H. Intramural adenofibroma of the fallopian tube .Light and electron microscopy.Cancer 1973;31:1433-1439.
- 5. De LaFuente A A.Benign mixedMuller antumoradenofibroma of the fallopian tube. Histopathology 1982;6: 661-6
- Pandey A ,Nandini NM,Sarkar A ,Tangri R,Bhattacharya S.Benign cystadenoma of fallopian tube:A case report .J Physiol Pathophysiol 2012:3:29-30

Legends Figure

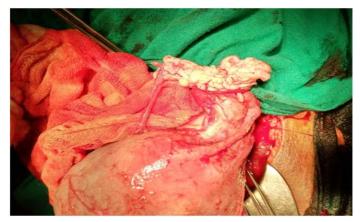

Figure 1: Gross appearance of fimbrial growth

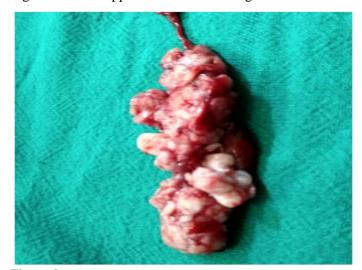

Figure 2

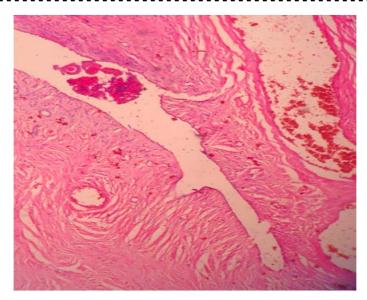

Figure 3: Histopathological examination shows Adenofibroma with decasualization of stroma with congestion