

International Journal of Medical Science and Advanced Clinical Research (IJMACR)

Available Online at:www.ijmacr.com

Volume - 6, Issue - 1, February - 2023, Page No.: 396 - 401

Histopathological Study of Placenta in cases of Intrauterine Fetal Death

¹Dr. Methe M. B., Associate Professor, MGM Medical College, Kamothe.

²Dr. Shilpi Sahu, Professor &HOD Pathology Department, MGM Medical College, Kamothe.

³Dr. Trupti Patil, Assistant Professor, MGM Medical College, Kamothe.

Corresponding Author: Dr. Methe M. B., Associate Professor, MGM Medical College, Kamothe.

How to citation this article: Dr. Methe M. B., Dr. Shilpi Sahu, Dr. Trupti Patil, "Histopathological Study of Placenta in cases of Intrauterine Fetal Death", IJMACR- February - 2023, Volume – 6, Issue - 1, P. No. 396 – 401.

Open Access Article: © 2023, Dr. Methe M. B., et al. This is an open access journal and article distributed under the terms of the creative commons attribution license (http://creativecommons.org/licenses/by/4.0). Which allows others to remix, tweak, and build upon the work non-commercially, as long as appropriate credit is given and the new creations are licensed under the identical terms.

Type of Publication: Original Research Article

Conflicts of Interest: Nil

Abstract

Background: Intrauterine death is unpredictable event & placenta play an important role in pregnancy outcome as nutrition of fetus relies on placental vasculature & further growth & development throughout pregnancy. Placenta is most accessible & readily evaluable specimen. Since many cases of IUFD are associated with placenta, so it important to study pathology placenta which gives insight into intrauterine events so as to prevent recurrent pregnancy loss.

Objectives:Study histopathological study of placenta to provide information regarding causes of IUFD so as to find out treatment options for their prevention in future pregnancies.

Materials &Methods:2-year study done on 50 placenta specimens at MGM medical college from December 2020 to December 2022. All the placenta specimens sent for histopathological examinations were studied. Autolysed specimens are excluded. Placenta were fixed in formalin after bread loafing at 1 cm interval ,2-4

sections from placental disc, 2 sections from membranes & one from umbilical cord were taken & histomorphology was studied on H & E sections.

Results: Histopathological study of placenta showed following findings Peri villous fibrin in 60% cases, intervillous haemorrhage in 55% cases, Calcification in 50% cases Prominent syncytial knots in 45% cases Cytotrophoblastic proliferation in 40% cases, Fibrinoid necrosis in 20% cases & Villitis in 10% cases.

Conclusion: Study of histomorphology of placenta gives information regarding abnormalities during pregnancy & thus evaluation of IUFD which will help in management of risks associated with future pregnancies.

Keywords: IUFD, Placenta Pathology.

Introduction

IUFD is a challenging Obstetric complication & its etiology is multifactorial with more than 60% causes attributed to placenta. Present study is done to understand the placental lesions underlying IUFD.¹

Worldwide 4 million intrauterine fetal deaths reported each year. In developing countries 1 in 200 pregnancies results in IUFD. In India perinatal death rate is 32/100 live birth &still birth rate is 9/1000 live birth.

Mother, fetus & placenta are in involved in complex process of fetal deaths. Thus examination of placenta provides records of pregnancy & effects of pregnancy changes reflecting intrauterine environment.¹

Placenta can be considered as diary of pregnancy which remains viable for several days after fetal death.^{2,3}

Considering the above facts study of placental pathology plays an important role in diagnosis of causes of fetal death & prevention of further recurrences. 1,2,3,4

Present study was done to find placental pathology in cases of intrauterine fetal death.

Material & methods

Study done at department of pathology from December 2020 to December 2022 in tertiary care hospital for detection of placental pathology in IUFD.

Total No. of Cases studied-50

Inclusion criteria

All the specimens of placenta received to histopathology department from cases of IUFD were studied.

Exclusion Criteria

Autolyzed specimens.

Specimens are collected after delivery & gross examination of membranes cord & placental disc was done.

Weight was taken & size of placenta in terms of length & smallest diameter was taken. Thickness was taken at the center of placental disc.

Maternal surface was examined for hematoma, calcifications, infarct, thrombus & cysts.

Fetal surface was examined for color, Transparency of membranes, vessels for thrombi, calcification, or sub chorionic fibrin, or nodule below the amnion or chorion.

Placenta was cut at distance of 1cm interval& kept for fixation for 24 hours. After fixation sections were taken as follows.

Placental disc: -2-4 sections

2 sections from basal plate of central region of placenta.

2 sections from periphery of placenta including basal plate & chorion.

Membranes: 2 sections

Bernischke technique of taking membrane roll for histopathological examination was done. Segment of 10 x 5 on was cut out & membranous segment rolled on forcep & placed in fixative & after hardening sections were given so that large area of membranes can be examined.

Umbilical cord: 1 section

Cut off from disc at 2.4 cm above its insertion into fetal membrane.

Discussion

In our study maternal clinical parameter like age & gravida was studied &we found that. It is most commonly seen in age between 20-25 (i.e.,Reproductive age) similar findings was in accordance with study done by Patel S et al (2014)² Dave et al (2016).³

IUFD causes were more in Primigravida similar to Ujjwal CHS et al (2013)⁴&Sharma I et al (2016)⁵

Causes of IUFD

Material Causes>Placental

Causes>foetalcauses70%25%5%Similarto study done by, Prasanna A et al (2015)⁶&Ujwalla CH et al (2013)⁵

Placental pathology in PIH

Total PIH cases 60% out of 50. choudharietal⁷, Prasanna Netal⁶, Patel S etal² also reported PIH as a leading cause.

Which was more seen in preterm similar to study done by Balu D etal.⁸

Gross finding of PIH were infarct, hematoma & calcification which was similar finding in Ratnamala S. etal study.⁹

Microscopic findings in PIH cases syncytial knots, cyto trophoblastic proliferation, fibrinoid necrosis&calcifications.

VijayalaxmiSetal& (2015) also found similar findings in their study. 10

Placental pathology in Gestational diabetes mellitus

GDM causing IUFD found in 15% cases/50 similar to study done by Patel s etal (2016).²

Grossly they showed calcification &inarctsimilar to study done by Ratnamala S et al. 10

Microscopy showed chorioamnionitis of membranes, syncytial knots,intergrillous hemorrhage similar to study done by Ratnamala S etal.¹⁰

Placental Pathology in Anemia

Anemia causing IUFD found in 25% cases

Grossly placenta showed infarction, calcification & retroplacental hematoma& microscopically they showed syncytial knots, perivillousfibrin& fibrinoid necrosis similar to Abaskeet al ^{11,1213}

Results

This was study done at tertiary care hospital on 50 placenta specimens for the duration of 2 years from December 2020 to December 2022.

Maximum number of IUFD cases (50%) found in 25 to 50 years of age group which were more common in primigravida (50%)

Male foetus was more than Female intrauterine fetal death i.e., 68%

We found that maternal causes of IUFD was the most common category of disorders (75%), followed by 20% Placental causes followed by 5% of fetal causes Among Maternal Causes,

Commonest causes of IUFD were found to be PIH 21 cases out of 35 (60%) Anemia in 10 out of 35 cases = 28.57%

GDM in 4 out of 35 cases = 11.40% shown in table 1 Among placental causes we found.9/12 (75%) cases were Abruptio Placenta2/12 (16.70%) cases were Oligohydraminios1/12 (8.3) % was Placenta Previea Results are shown in table 2

Gross findings of placenta from IUFD cases were as follows Calcification in 27 cases, Infarct in 18 cases & hematoma in 12 cases as shown in table 3

His to patho logical examination revealedFibrinoid necrosis in 10 /50 cases =20%Villitis & hydropic villi 5& 6 cases (10 & 12% respectively)Hemorrhage in 23cases =46%Peri villous Fibrin in 30 cases =60%Syncytial knots in 22 cases =44%Cytotropho blastic proliferation in 20 cases=40%casesResults are shown in table 4

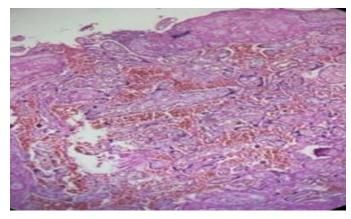

Figure 1: Intervillous hemorrhage

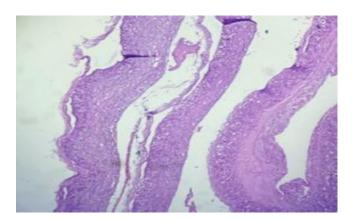

Figure 2:Membrane inflammation

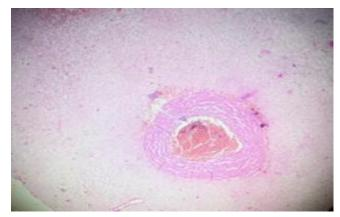

Figure 3:Arterial thrombus

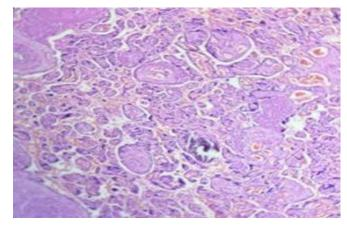

Figure 4:Intravillous calcification

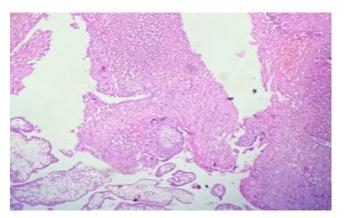

Figure 5: Fibrinoid necrosis & inflammation

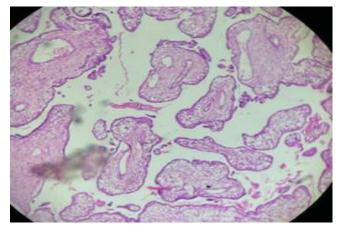

Figure 6: Oedematous villi & syncytial knots

Table 1: Maternal causes of IUFD

Material	Number of	Percentage
Causes of	Causes(n=35)	(%)
IUFD		
PIH	21	60%
GDM	04	28.57%
Anaemia	10	11.40%

Table 2: Placental causes of IUFD

Placental Causes of	Number of	Percentage
IUFD	Causes (n=12)	(%)
Placental Abruption	09	75%
Placenta Previa	01	16.7%
Obligohydramnios	02	8.3%

Table 3: Gross findings of placenta in IUFD

Causes of IUFD	Calcification	Infarct	Hematoma
	27/50	18/50	15/50
PIH	16	9	5
GDM	1	2	2
Anemia	5	4	0
Placenta Previa	3	2	1
Placental	1	1	6
Abruption			
Oligohydramnios	1	0	1

Table 4: Microscopic findings in IUFD cases

Microscopic	Number of Causes	Percentage
findings of placenta	(50)	
in IUFD		
Peri villous fibrin	30	60%
Intervillous	23	46%
haemorrhage		
Syncytial Knots	22	44%
Cytotrophoblastisc	20	40%
proliferation		
Fibrinoid necrosis	10	20%
Villitis	5	10%
Hydropic villi	6	12%

Conclusion

Study of Placenta pathology gives information regarding abnormalities during pregnancies & thus evaluation of IUFD. In present study PIH & anaemia are most common causes of IUFD which is associated with retroplacental insufficiency leading to placental inarction & fibrinoid necrosis. Thus study of placental pathology in IUFD cases helps to find out causes of IUFD & thus management of risks associated with future pregnancies

References

1. Pramod Borde, SujataR. Kanetkar, Pradnya et al. Study of placental pathology in cases of intrauterine fetal

- death, Annals of lab medicine & Pathology, 2018;5(10):812-816
- 2. Patel S. Thaker R, Shah P, Majllmder S. Study of causes and complications of intrauterine fetal death (IUFD). Int J Reprod Contracept ObstetGynecol 2014: 3:931-5.
- 3. Dave A, Patidar R, Goyal S, Dave A. Intrauterine fetal demise-a tragic event: a study of its epidemiology, causes and methods of induction, Int J Reprod Contracept ObstedGynecol 2016; 5: 1316-21.
- 4. Ujwala CH, shyamalaGuruvare, Sudha S Bhat, Lavanya Rai,Sugandhi Rao, Evaluation of placenta in Fetal Demise andFetal growth Restriction. Journal of Clinical and Diagnostic Research. 2013; 11:2530-2533.
- 5. Sharma I, Bansal A. Eclampsia: maternal and perinatal outcome among tribal population of Bastar, Chhattisgarh, India in a tertiary care Centre. Int J Reprod Contracept ObstetGynecol 2016: 5:1887-91.
- 6. Prasanna N, Mahadev Appa K, Ant Aratani RC, Lok are L. Cause of death and associated conditions of stillbirths. Int JReprod Contracept Obstet Gynecol 2015; 4:1970-4.
- 7. Choudhary A, Gupta V. Epidemiology of Intrauterine FetalDeaths: A Study in Tertiary Referral Centre In Uttarakhand.Journal of Dental and Medical Sciences (IOSR-JDMS) Mar.2001,13 (3): 03-06.
- 8. Balu D, Nayak A, Swarup A. A study of intrauterine fetal death in a tertiary care hospital. Int J ReprodContraceptObstetGynecol 2015; 412028-31.
- 9. RatnamalaS,Sunil S. Patil, Pradip W.Sambarey et al. Clinical correlation with Pathology of placenta in medical disorders of pregnancy & its comparison in normal pregnancy. International journal of Reproduction,Contraception,Obstetrics&

Gynaecology.Jan 2017;6(1):127+

- 10. Vijayalakshmi B. Sunitha Kitteli. "A Study of Histopathological Changes of Placenta in Pre-Eclampsia and Perinatal Outcome". Journal of Evolution of Medical and Dental Sciences 2015; 4 (67); 11667-11673.
- 11. Patel S, Sirpurkar M, Patel MS. A retrospective study to evaluate etiological factors associated with intrauterine fetal death, at tertiary referral Centre. Int J Reprod Contracept ObstetGynecol 2O16; 5:970-5
- 12. Salge AK, Rocha KM, Xavier RM, Ramalho WS, Rocha E'L, Guimara-es JV, et al.Macroscopic placental chages associated with fetal and maternal events in diabetes mellitus, clinics, 2013; 67(10):1203-1208.
- 13. Baske A. Histological Changes of Placenta in Maternal Anemia. Indian Journal of Basic and Applied Medical Research. Sept 2017; 06(4); 78-87.
- 14. Denise A. Elsasser, Cande V. Ananth, Vinay Prasad, Anthony M. Vintzileos, Diagnosis of Placental Abruption: Relationship between Clinical and Histopathological Findings. Eur J ObstetGynecolReprod Biol. 2010 February; 148(2):125.