

International Journal of Medical Science and Advanced Clinical Research (IJMACR) Available Online at:www.ijmacr.com Volume – 6, Issue – 1, February - 2023, Page No. : 316 - 320

A case report of respiratory failure caused by Pneumocystis Jiroveciiin Carcinoma prostate patient with metastasis.

¹Dr. Ankita Chaurasia, MD, DNB Microbiology, Senior Resident, Department of Microbiology Homi Bhabha Cancer Hospital, Varanasi Uttar Pradesh, India

²Dr. Vijeta Bajpai, MD, DNB Microbiology, Assistant Professor, Department of Microbiology, Homi Bhabha Cancer Hospital, Varanasi, Uttar Pradesh, India.

³Dr. Sujit Bharti, MD, DNB Microbiology, Assistant Professor, Department of Microbiology, Homi Bhabha Cancer Hospital, Varanasi, Uttar Pradesh, India.

⁴Dr. Rahul Sarode, MD, DNB Microbiology, Assistant Professor, Department of Microbiology, Homi Bhabha Cancer Hospital, Varanasi Unit of Tata Memorial Centre, Mumbai.

⁵Dr. Shashank Tiwari, MD Anaesthesiology, Assistant Professor, Department of Anaesthesia, Homi Bhabha Cancer Hospital, VaranasiUnit of Tata Memorial Centre, Mumbai.

⁶Dr. Anwita Mishra, MD, DNB Microbiology, Senior Resident, Department of Microbiology Homi Bhabha Cancer Hospital, Varanasi Uttar Pradesh, India.

Corresponding Author: Dr. Vijeta Bajpai, MD, DNB Microbiology, Assistant Professor, Department of Microbiology, Homi Bhabha Cancer Hospital, Varanasi, Uttar Pradesh, India.

How to citation this article: Dr. Ankita Chaurasia, Dr. Vijeta Bajpai, Dr. Sujit Bharti, Dr. Rahul Sarode, Dr. Shashank Tiwari, Dr. Anwita Mishra, "A case report of respiratory failure caused by PneumocystisJirovecii in Carcinoma prostate patient with metastasis", IJMACR- February - 2023, Volume – 6, Issue - 1, P. No. 316 – 320.

Open Access Article: © 2023, Dr. Vijeta Bajpai, et al. This is an open access journal and article distributed under the terms of the creative commons attribution license (http://creativecommons.org/licenses/by/4.0). Which allows others to remix, tweak, and build upon the work non-commercially, as long as appropriate credit is given and the new creations are licensed under the identical terms.

Type of Publication: Case Report

Conflicts of Interest: Nil

Abstract

The whole world is facing pandemic of Coronavirus disease (Covid-19) has rapidly spread across the world.In present scenario early diagnosis of infections caused by atypical organisms is misdiagnosed or underdiagnosed. Here we present a case report of Pneumocystitisjiroveci pneumonia in Carcinoma prostate patient. The diagnosis was done on basis of clinical condition, radiological and microbiology findings. Definitive treatment of cotrimoxazole was started, however patient succumbed to death.

Introduction

Pneumocystisjirovecii is a fungus which causes serious infection as Pneumocystis pneumonia (PCP). Individuals with weakened immune system like HIV/AIDS, on corticosteroids, malignancy and solid organ transplant

are most susceptible to this infection (1). In high-risk individuals Pneumocystis jirovecii has affinity for lungs (2). It develops in Haematological malignancy and stem cell transplantation patients mainly (3). PCP infection is rare in solid cancer patients (4). Here we present a case of Carcinoma prostate with Grade group IV (WHO Classification 2016) presented in ICU with high grade fever and respiratory failure which was not responding to high end antibiotics. The diagnosis of PCP was done, and treatment was started accordingly, however patient succumbed to death.

Case Report

A 63 old male diagnosed with carcinoma prostate with bony metastasisGrade group IV(WHO Classification 2016) received Cisplatin 5 days back presented with fever and deranged liver function tests such as increased serum Aspartate Aminotransferase (334U/L), increased serum Alanine Transferase (116U/L), increased serum Alkaline Phosphatase (1102U/L), hyperbilirubinemia (direct bilirubin8.2mg/dl), hepatomegaly anddyspnoea with desaturation spo2(85%). Patient was admitted in ICU and put on non-invasive ventilator. Complete blood count showed low haemoglobin 6.7g/dL, decreased platelets 89x10⁹/L, increased total WBC count 38.92 $*10^{9}$ /L, increased neutrophils (83.5%) and increased absolute lymphocytes $(4.5*10^9/L)$. The first diagnosis was made of covid 19 on basis of patient condition. Lung High resolution Computed Tomography scan was done which showed mild to moderate pleural effusion. Covid-19 RTPCR was done which came out negative. Patient was started with on antibiotics piperacillintazobactam (80/10 mg per kg), azithromycin (30mg per kg) and teicoplanin (6mg per kg). In spite of preliminary antibiotics; desaturation sustained and patient was intubated. On follow up High resolution computed topography of thorax showed ground glass opacity in Figure 1. Therefore, higher end anti-biotics as meropenem, clindamycin and primaquine also added as patient was not responding to previous antibiotics.Covid- 19 RTPCR test was repeated again as patient showed ground glass opacity in the lungs, which came out to be negative again.

Bronchial alveolar fluid (BAL) sample was collected and sent to microbiology laboratory for culture and microscopy. In view of suspicion of PCP Pneumonia, Giemsa stain of BAL sample was prepared which showed thin-walled oval, distorted round or cress centrictrophozoitesform suggestive of Pneumocystis jirovecii, also Gram stain showed few Gram-negative bacilli and budding yeast cells with pseudo hyphae. Aerobic culture of the specimen showed growth of Acinetobacter baumannii sensitive to amikacin, ciprofloxacin, cefeperazone-sulbactum, gentamicin, piperacillin-tazobactam, minocycline, tigecycline, and colistin and resistant to ceftazidime, cefepime, imipenem, meropenem.

Therefore, based clinical, radiological on and microbiological finding, final diagnosis of PCP pneumonia was made, and patient was started with tablet cotrimoxazole (15 mg/kg).Because of poor socioeconomic condition patient got discharge against medical advice and further follow up was done on telephonic conversation only which revealed patient succumbed to death after 24 hrs discharge from hospital.

Discussion

Pneumocystis jiroveciiover the years belonged to genus of protozoa, but now on basis of ribosomal RNA classified as ascomycetous fungi (6). The major target populations for Pneumocystis pneumonia are children with primary immuno deficiency diseases and patients of

Dr. Vijeta Bajpai, et al. International Journal of Medical Sciences and Advanced Clinical Research (IJMACR)

all ages receiving corticosteroids and immunosuppressive therapy in organ transplant patients and for the treatment of cancer(7).

Pneumonia caused by Pneumocystis jirovecii is lethal and causing mortality in immunocompromised patients. Mortality due to PCP is high in immunocompromised states (8). Symptoms in PCP are non-specific low-grade fever, progressive dyspnoea and non- productive cough. Diagnosis of Pneumocystis jiroveciipneumonia depends upon clinical evaluation, symptoms, risk factors, radiologic findings and microbiology reports.The organism can be seen in various respiratory specimens induced sputum, bronchial-alveolar-lavage, tracheal secretions and pleural fluid (9). Final diagnosis of Pneumocystis jiroveci ire quires detection and identification depends solely microscopically as it Table 1: Comparison of our case report with different stud cannot be cultured (2). In high-risk individuals and suspicion patients treatment should be started (10). Trimethoprim-sulfamethoxazole is the treatment of choice with a dose of 15-20mg/kg/day in 2 divided doses for 21 days and use of corti costeroids helps in good prognosis of the patient (11)(2).

PCP prevalence is most common in HIV infected patients. In oncology patient's PCP has been reported in Hema to-oncology patient. Presence of PCP in solid tumour cancer patient is an uncommon finding. As the patient is immunocompromised and of rural background, so the chances of infection are more common to other diseases. In this pandemic scenario any patients with fever and respiratory illness first differential diagnosis is Covid-19. Hence, we should not neglect atypical causes of pneumonia in immunocompromised individuals.

Table 1: Comparison of our case report with different studies in and correlation of outcome in such patients.

Sn.	Study	Immunocompromised	Specimen used for	Treatment	Duration of	Outcome
		condition	diagnosis		hospital Stay	
1.	Our Case	Carcinoma prostate	Bronchial alveolar	Cotrimoxazole	9 Days	Succumbed
	Report		fluid (BAL)			
2.	Mathew et al	Breast Carcinoma	BAL	Cotrimoxazole	NA	Succumbed
	1997 (12)					
3.	Shinohora et	Breast Carcinoma	BAL	Cotrimoxazole	NA	Survived
	al 2013 (13)					
4.	Yoon et al	Stomach carcinoma	BAL	Cotrimoxazole	NA	Survived
	2010(14)					

Conclusion

In the present situation it is very crucial to identify right infectious agent in a set up like cancer hospital where patients are immunocompromised and susceptible to many atypical organisms. There is need to do the right investigations and make simultaneously differential diagnosis other than Covid-9 also. An early and prompt diagnosis will help in right diagnosi, start of early definitive treatment and therefore reducing mortality in such patients.

References

1. Pneumocystis pneumonia | Fungal Diseases | CDC [Internet]. 2020 [cited 2020 Dec 30]. Available from: https://www.CDC.gov/fungal/diseases/pneumocystispneumonia/index.html 2. Truong J, Ashurst JV. Pneumocystis Jiroveci Pneumonia. In: StatPearls [Internet]. Treasure Island (FL): StatPearls Publishing; 2020 [cited 2021 Jan 20]. Available from:

http://www.ncbi.nlm.nih.gov/books/NBK482370/

3. Gal AA, Plummer AL, Langston AA, Mansour KA. Granulomatous Pneumocystis carinii pneumonia complicating Hematopoietic cell transplantation. Pathol Res Pract. 2002;198(8):553–8; discussion 559-561.

4. Varthalitis I, Aoun M, Daneau D, Meunier F. Pneumocystis carinii pneumonia in patients with cancer. An increasing incidence. Cancer. 1993 Jan 15;71(2):481–5.

5. Weng L, Huang X, Chen L, Feng L-Q, Jiang W, Hu X-Y, et al. Prognostic factors for severe Pneumocystis jiroveci pneumonia of non-HIV patients in intensive care unit: a bicentric retrospective study. BMC Infect Dis. 2016 Sep 29;16(1):528.

6. Edman JC, Kovacs JA, Masur H, Santi DV, Elwood HJ, Sogin ML. Ribosomal RNA sequence shows Pneumocystis carinii to be a member of the fungi. Nature. 1988 Aug 11;334(6182):519–22.

7. William G. Merz and Roderick J. Hay. Topley and Wilson's Mycology. 10th ed. 608 of 868.

8. Hitzenbichler F, Mohr A, Sulzberger B.
 Pneumocystis – jirovecii-Pneumonie – Eine opportunistische Infektion im Wandel. Internist. 2019
 Jul 1;60(7):669–77.

9. Bollée G, Sarfati C, Thierry G, Bergeron A, de Miranda S, Menotti J, et al. Clinical Picture of Pneumocystis jiroveci Pneumonia in Cancer Patients. Chest. 2007 Oct 1;132(4):1305–10.

10. Newberry L, O'Hare B, Kennedy N, Selman A, Omar S, Dawson P, et al. Early use of corticosteroids in infants with a clinical diagnosis of Pneumocystis jiroveci

pneumonia in Malawi: a double-blind, randomised clinical trial. Paediatr Int Child Health. 2017 May;37(2):121–8.

11. Brake Meier S, Pfau A, Zukunft B, Budde K, Nickel P. Prophylaxis and treatment of Pneumocystis Jirovecii pneumonia after solid organ transplantation. Pharmacol Res. 2018 Aug; 134:61–7.

12. Kulke MH, Vance EA. Pneumocystis carinii Pneumonia in Patients Receiving Chemotherapy for Breast Cancer. Clin Infect Dis. 1997 Aug;25(2):215–8.

13. Shinohara T, Yasui M, Yamada H, Fujimori Y, Yamagishi K. Pneumocystis pneumonia during Postoperative Adjuvant Chemotherapy for Breast Cancer [Internet]. Vol. 2013, Case Reports in Oncological Medicine. Hinda Wi; 2013 [cited 2020 Dec 29]. p. e954346. Available from: https:// www. hindawi. com/ journals/crionm/2013/954346/

14. Yoon SY, Ki HK, Kim SY, Cho YH, Lee HG, Yoo M-W. Pneumocystis carinii pneumonia in gastric cancer patients without acquired immune deficiency syndrome:
3 cases report and literature review. J Korean Surg Soc. 2012 Jul;83(1):50–5.

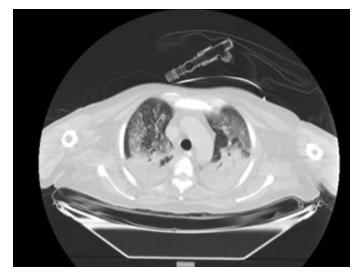

Figure 1: CT of lung showing Ground glass opacity.

 Image: Control (Control (C

Figure 2:

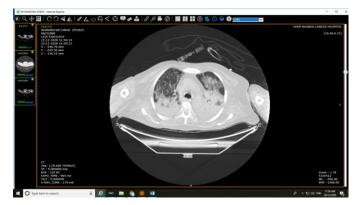

Figure 3:

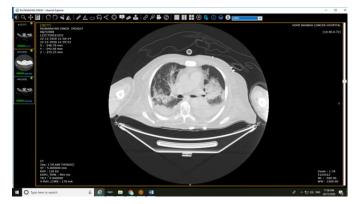

Figure 4:

