

International Journal of Medical Science and Advanced Clinical Research (IJMACR)

Available Online at:www.ijmacr.com

Volume - 6, Issue - 6, November - 2023, Page No.: 62 - 67

Invasive Lobular Carcinoma of Breast - Study of 6 Cases

¹Nanda Patil, Professor, Department of Pathology, Krishna Vishwa Vidyapeeth, Karad, Maharashtra.

¹Suresh Bhosale, Professor, Department of Surgery, Krishna Vishwa Vidyapeeth, Karad, Maharashtra.

¹Sujata Kanetkar, Professor and Head of department, Department of Pathology, Krishna Vishwa Vidyapeeth, Karad, Maharashtra.

²Devika Borade, Tutor, Department of Pathology, Krishna Vishwa Vidyapeeth, Karad, Maharashtra.

²Pranjal Shah, Tutor, Department of Pathology, Krishna Vishwa Vidyapeeth, Karad, Maharashtra.

³Manasi Bhade, Tutor, Department of Pathology, Krishna Vishwa Vidyapeeth, Karad, Maharashtra.

Corresponding Author: Devika Borade, Tutor, Department of Pathology, Krishna Vishwa Vidyapeeth, Karad, Maharashtra.

How to citation this article: Nanda Patil, Suresh Bhosale, Sujata Kanetkar, Devika Borade, Pranjal Shah, Manasi Bhade, "Invasive Lobular Carcinoma of Breast – Study of 6 Cases", IJMACR- November - 2023, Volume – 6, Issue - 6, P. No. 62 – 67.

Open Access Article: © 2023, Devika Borade, et al. This is an open access journal and article distributed under the terms of the creative common's attribution license (http://creativecommons.org/licenses/by/4.0). Which allows others to remix, tweak, and build upon the work non-commercially, as long as appropriate credit is given and the new creations are licensed under the identical terms.

Type of Publication: Case Report

Conflicts of Interest: Nil

Abstract

Invasive lobular carcinoma of the breast comprises 6.3% of all breast cancers. It is the second most common histological type of breast cancer. This tumour presents in older age group patients. Synchronous and metachronous behaviour is noted. Distinct characteristic features include bland morphology and distant metastasis.

We present 6 cases of Invasive Lobular carcinoma of breast to highlight the pattern of disease, clinical presentation and histopathological findings for early investigation and treatment.

Keywords: Breast, Cancer, Invasive, Lobular.

Introduction

Breast cancer is the most common malignancy in women and accounts for 19% of cancer deaths in women¹. Common histological type is Infiltrating Duct Carcinoma seen in 90% of all invasive breast cancers while lobular carcinoma accounts 6.3% of all breast cancers². The incidence of Invasive Lobular Carcinoma has been increasing which is postulated to be secondary to increased use of combined hormonal replacement therapy³. It differs from Infiltrating Duct Carcinoma by its distinct age group, clinical presentation, microscopic features as well as behavioural pattern.

We present 6 cases of Invasive Lobular Carcinoma to highlight the pattern of disease, clinical presentation and histopathological findings for early investigation and treatment.

Table 1: Summary of clinicopathological findings.

Sn.	Age	Clinical	Radiology findings	FNAC	Gross	Microscopic findings	RB score, IHC.
		findings					
1.	50/F	Lump in right	BIRADS IV C.	Highly	Multiple, grey, white	Invasive Lobular Carcinoma	9
		breast since 1	Ill-defined lump.	suspicious	streaks like lesions	(Multifocal) ; both classic	Grade III.
		month.	No calcifications.	for	measuring 4.1 x 3.8 x	and pleomorphic. Total	ER+
		Nipple was		carcinoma	2.5 cm in upper	Lymph nodes- 14 Involved –	PR+
		retracted.		cells.	quadrant of right	8/14 lymph nodes.	Her-2 neu -
					breast at 12o'clock		
					position.		
2.	69/F	4 x4 cm	BIRADS V.	Positive for	3.8 x 2.5 x 2.1 cm	Invasive Lobular Carcinoma	7 Grade II.
		painless,	Microcalcific	carcinoma	located in upper inner	(Multifocal) ; both classic	ER+ PR+ Her-2
		hard, fixed	ations noted.	cells.	quadrant - Hard in	and pleomorphic. Total	neu -
		lump in right			consistency	Lymph nodes- 14 Involved –	
		breast since 4				10/14 lymph nodes.	
		months.					
3.	73/F	Lump in left	BIRADS V.	Positive for	9 x 7.5 x 4 cm in upper	Mixed Invasive Ductal and	9 Grade III.
		breast since 6	Ill-defined lump.	carcinoma	inner quadrant.	Invasive Lobular	ER+ PR+ Her-2
		months.	No calcifications.	cells.		Carcinoma- Classic type.	neu -
						Total Lymph nodes- 12	
						Involved lymph nodes- 0/12	
4.	48/F	Lump in left	BIRADS IV C.	Epithelial	2.9 x 2.3 x 2 cm	Invasive Lobular Carcinoma	5 Grade I.
		breast since 1	Ill-defined lump.	proliferative	located in central	- Classic variant. Total	ER+PR+Her-2
		month	Microcalcification	lesion with	subareolar region.	lymph nodes – 24. involved	neu -
			s present.	mild to		lymph nodes – 5/24.	
				moderate			
				atypia.			
5.	65/F	Lump in left	Satellite nodules	Epithelial	0.4 x 0.3 x 0.1 cm.	Invasive Lobular Carcinoma	5Grade I.
		breast since 2	on PET scan	proliferative		– Classic variant.	ER+ PR+ Her-2
		months		lesion.			neu -
6.	35/F	Lump in right	BIRADS V	Positive for	3.2 x 2.2 x 1.8 cm	Invasive Lobular Carcinoma	8 Grade III
		breast since 4		carcinoma		– Classic and pleomorphic.	ER+ PR+ Her-2
		months		cells		Total lymph nodes – 35	neu -
						involved lymph nodes –	
						23/35	

Figure 1: Gross image of well-defined lump

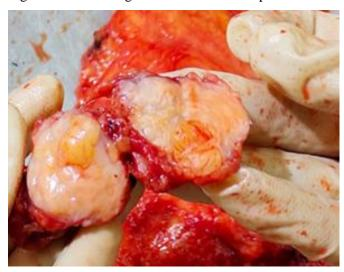

Figure 2: Gross image of ill-defined lump

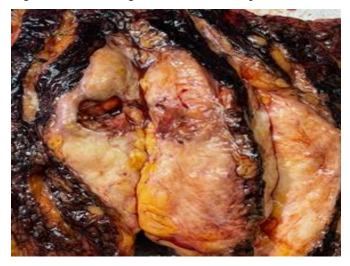

Figure 3: Photomicrograph of invasive Lobular carcinoma showing Indian file pattern. (40 X H&E)

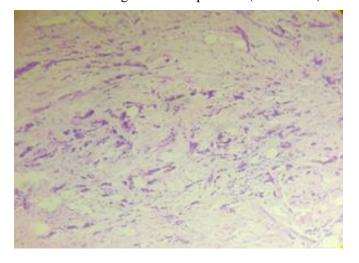

Figure 4: Pleomorphic variant of Invasive Lobular Carcinoma. Tumor cells arranged in small(100 X H&E)

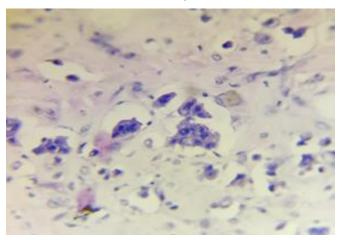

Figure 5 : Perineural invasion (100 X H&E)

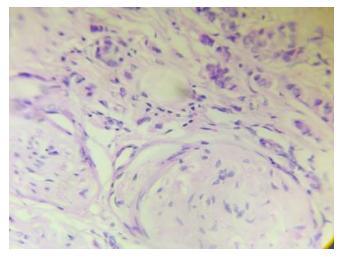

Figure 6: Classic Variant of Invasive Lobular Carcinoma, targetoid pattern (40 H&E)

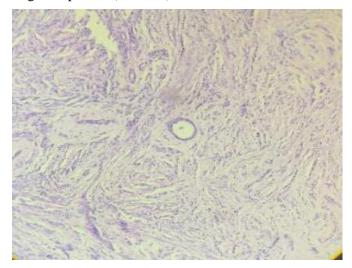

Figure 7: Tumour Emboli (100 X H&E)

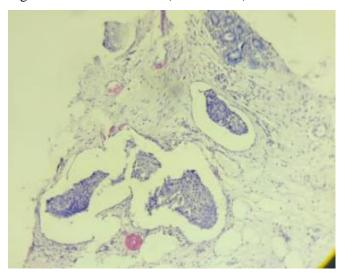

Figure 8: Invasive Ductal Carcinoma (100 X H&E)

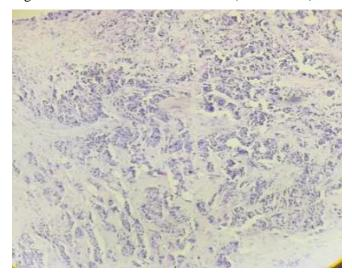

Figure 9: Lymph node metastasis (40 X H&E)

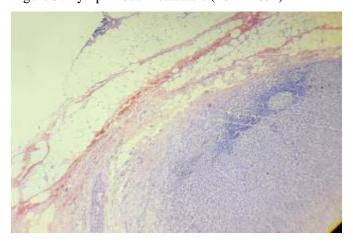

Figure 10: Lymph node metastasis (40 X H&E)

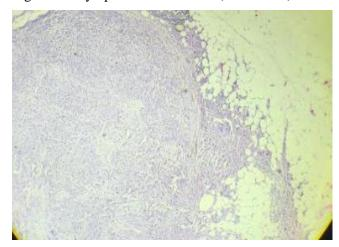

Age group ranged from 35 - 73 years with mean age of 56 years. All cases were female patients. In 50% (3) cases, tumour was seen in left breast while in remaining 50% (3) cases, tumour was seen in right breast. Duration of complaints range was from 1-12 months. 50% (3) cases presented with lump in left breast, out of which in 2 cases, lump was ill defined and hardly palpable. In the remaining 1 case, lump was seen since 2 months measuring 2.7 x 2.6 x 1 cm but after gross dissection, tumour was only of 0.4 cm in size while remaining tissue was showing fibrocystic change. Nipple retraction was noted in 33% (2) cases. Mammography was done in 5 cases and PET-CT scan of body was done in 1 case. 3 out of 5 cases (60%) revealed BIRADS IV while 2 cases were BIRADS V. The lump was ill defined in 4 out of 5 cases (80%). Calcification was noted in 2 out of 5 cases (40%). PET CT scan of body was done in 1 case which showed hypermetabolic soft tissue mass lesion with satellite nodules in left breast and showed involvement of left axillary, deep pectoral and supraclavicular lymph nodes. FNAC was done in all 6 cases out of which in 4 cases (66%), definitive diagnosis of malignancy could not be given and in 2 cases, diagnosis was given as positive for carcinoma cells (33%).

Modified Radical Mastectomy (MRM) was done in 5 out of 6 cases and excision biopsy was done in remaining 1

case. Histopathological examination revealed Mixed Invasive Ductal and Invasive Lobular Carcinoma (Classic) in 1 out of 6 cases (16.66%) with no metastasis in axillary lymph nodes. In remaining 5 cases, Invasive Lobular Carcinoma was seen out of which 4 cases (80%) were classic and pleomorphic variant of Invasive Lobular Carcinoma with metastasis in axillary lymph nodes. 2 cases (20%) were classic variant of Invasive Lobular Carcinoma with axillary lymph node metastasis in 1 case. Axillary lymph node dissection was not received in excision biopsy case. Multifocal tumour was seen in 4 out of 6 cases (80%). Richardson-Bloom (RB) score was grade III in 3 out of 6 cases (50%), 1 of which was Mixed Invasive Ductal and Invasive Lobular Carcinoma while remaining 2 were Invasive Lobular Carcinoma - classic and pleomorphic variant. RB score was 7 (grade II) in 1 out of 6 cases diagnosed as Invasive Lobular Carcinoma (classic + pleomorphic) while in 2 out of 6 cases, the score was 5 (Grade I).

Discussion

Invasive Lobular Carcinoma has distinct behavioural pattern. Patients with this carcinoma tend to be slightly older than those with non-lobular invasive carcinoma with mean age of 64 years⁴. In our case, mean age was 56 years. Invasive Lobular Carcinoma in many cases has no symptoms and is diagnosed incidentally as a suspicious screening area on mammogram. In other cases, clinician observes a thick or swollen area in the breast without formation of lump^{5,6}. Similar observation was noted in our 4 out of 6 cases. Invasive Lobular Carcinoma is characterised by multifocality in ipsilateral breast and are often bilateral^{7,8}. Bilaterality was not seen in our cases, however, multifocality was noted in 4 out of 6 cases. On mammography, architectural distortion is commonly seen while microcalcifications are less commonlynoted⁹. In 2

out of 6 cases (33.33%), microcalcification was noted. 60% of the patients have lymph node metastasis or distant organ metastasis. In our cases, out of 5 cases where axillary lymph node dissection was received, 4 cases revealed lymph node metastasis while distant organ metastasis was not seen in our cases. One of the distinctive features of Invasive Lobular Carcinoma is spread to bones, peritoneum and retroperitoneum. Late development of distant metastasis is unique feature of Invasive Lobular Carcinoma¹⁰.

Invasive Lobular Carcinoma differs from Invasive Ductal Carcinoma in its morphological appearance. The characteristic histopathological features are discohesive population of neoplastic cells with low nuclear grade, without tubule formation. Discohesive cells are arranged in atypical single file pattern without destruction of breast tissue. Tumour cells are usually seen in concentric pattern around existing ducts and lobular units termed as targetoid pattern. Histological variants of Invasive Lobular Carcinoma are classic, solid, pleomorphic, tubulo-lobular, alveolar, signet ring, mixed type. The pleomorphic variant exhibits significant cytologic atypia. The cells are larger and may also be compared to signet ring cells filled with mucin with eccentric nuclei^{11,12}. The majority of Invasive Lobular Carcinoma are oestrogen and progesterone receptor positive and do not express Her-2 neu¹³. Similar observation was noted in our cases. Absence or reduction of membranous E-cadherin staining is useful but not necessary for diagnosis of Invasive Lobular Carcinoma. Other positive IHC markers are GATA-3, GCDFP, Mucicarmine¹³.

Conclusion

Invasive Lobular Carcinoma has distinct clinical presentation, mammographic features and morphological features on histopathological examination. Non specific

symptomatology can delay the definitive diagnosis and treatment. Knowledge of the spread of disease is necessary for accurate timely diagnosis and early treatment.

References

- Arrangoiz R, Papavasiliou P, Dushkin H, Farma JM.
 Case report and literature review: Metastatic lobular carcinoma of the breast an unusual presentation. Int J Surg Case Rep. 2011;2(8):301-5. doi: 10.1016/j.ijscr.2011.06.010. Epub 2011 Oct 12. PMID: 22096760; PMCID: PMC3215247.
- 2. Li C.I., Anderson B.O., Daling J.R., Moe R.E. Trends in incidence rates of invasive lobular and ductal breast carcinoma. JAMA. 2003;289:1421–1424.
- Sastre-Garau X., Jouve M., Asselain B., Vincent-Salomon A., Beuzeboc P., Dorval T. Infiltrating lobular carcinoma of the breast: clinicopathological analysis of 975 cases with reference to data on conservative therapy and metastatic patterns. Cancer. 1996;77:113–120.
- M. Boukhechba, H. Kadiri, B. El Khannoussi, "Invasive Lobular Carcinoma of the Breast with Extracellular Mucin: Case Report of a New Variant of Lobular Carcinoma of the Breast", Case Reports in Pathology, Article ID 5362951, 3 pages, 2018.
- Yousef GM, Gabril MY, Al-Haddad S, Mulligan AM, Honey RJ. Invasive lobular carcinoma of the breast presenting as retroperitoneal fibrosis: a case report. J Med Case Rep. 2010 vol 9;(4):175. doi: 10.1186/1752-1947-4-175. PMID: 20534162; PMCID: PMC2901262.
- Shakoor MT, Ayub S, Mohindra R, Ayub Z, Ahad A.
 Unique presentations of invasive lobular breast cancer: a case series. Int J Biomed Sci. 2014

- Dec;10(4):287-93. PMID: 25598762; PMCID: PMC4289705.
- Fechner, R.E. (1972), Infiltrating lobular carcinoma without lobular carcinoma in situ. Cancer, 29: 1539-1545. https://doi.org/10.1002/10970142(197206)29: 6<1539::AID-CNCR2820290618>3.0.CO;2-P
- 8. Shakoor MT, Ayub S, Mohindra R, Ayub Z, Ahad A. Unique presentations of invasive lobular breast cancer: a case series. Int J Biomed Sci. 2014;10(4):287-93. PMID: 25598762; PMCID: PMC4289705
- Tan, P H, Schnitt, S J, van de Vijver, M J, Ellis, I O, Lakhani, S R 2015Histopathology 66, 761–770.
 DOI: 10.1111/his.12463 Papillary and neuroendocrine breast lesions: the WHO stance
- A. Bamias, G. Baltayiannis, S. Kamina, M. Fatouros,
 E. Lymperopoulos, N. Agnanti, E. Tsianos, N. Pavlidis, Rectal metastases from lobular carcinoma of the breast: Report of a case and literature review,
 Annals of Oncology, Volume 12, Issue 5.
- 11. Benfiguig A, Anciaux ML, Eugène CI, Benkémoun G, Etienne JC. Métastase gastrique d'un cancer du sein survenant après un intervalle libre de 30 ans [Gastric metastasis of breast cancer occurring after a cancer-free interval of 30 years]. Ann Gastroenterol Hepatol (Paris). 1992;28(4):175-7. French.
- 12. P.P Rosen, "Rosens Breast pathology", in Rosen's Breast pathology, P.P Rosen, Ed.Philadelphia, 3rd edition, 2009, Lippincott Williams and Wilkins, pp. 690-705.
- 13. Lal P, Tan LK, Chen B. Correlation of HER-2 status with estrogen and progesterone receptors and histologic features in 3,655 invasive breast carcinomas. Am J Clin Pathol. 2005;123(4):541-6.